



MP Debray

Homme, 46 ans.

Décompensation cardiaque globale







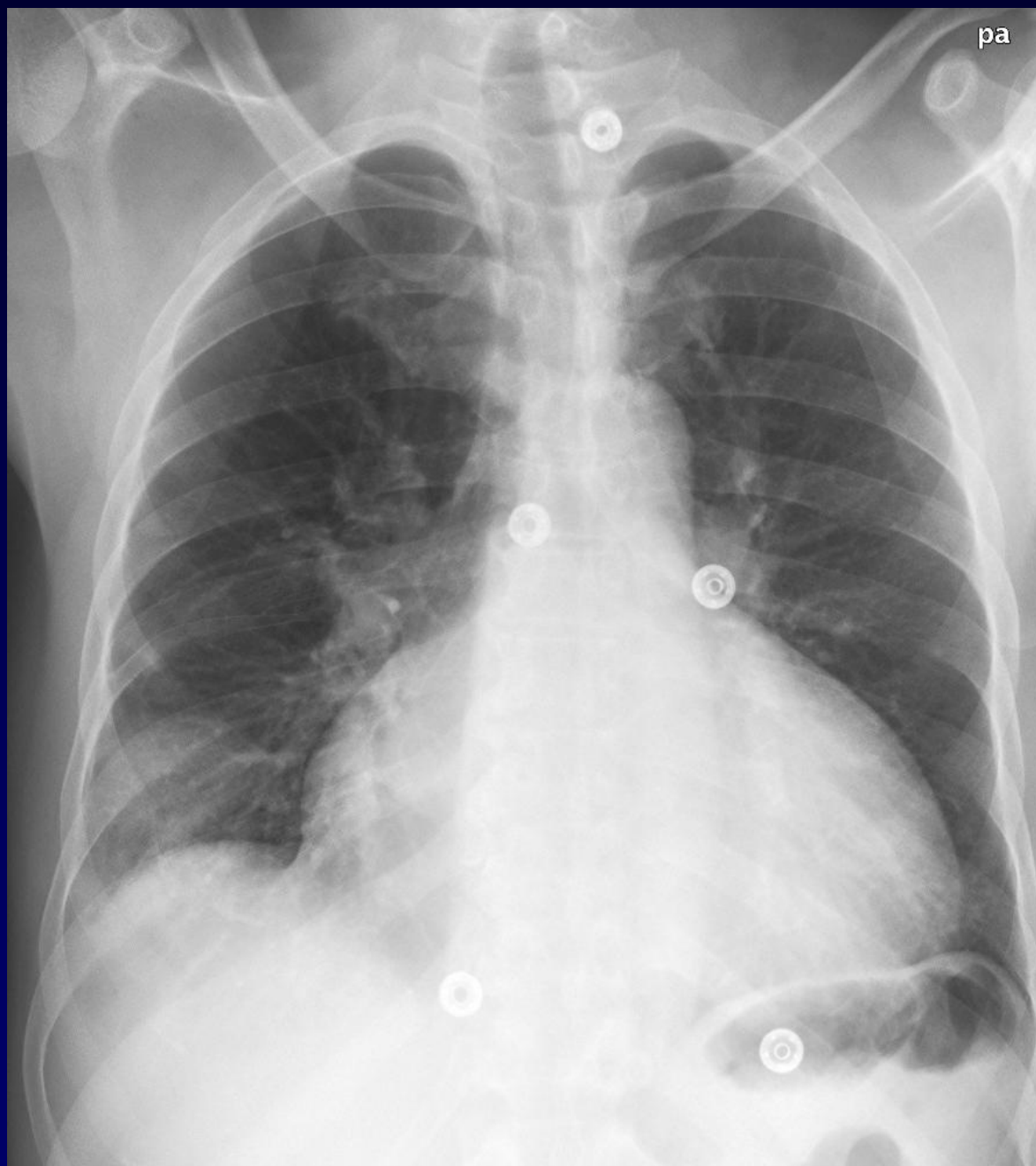

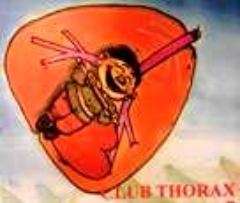

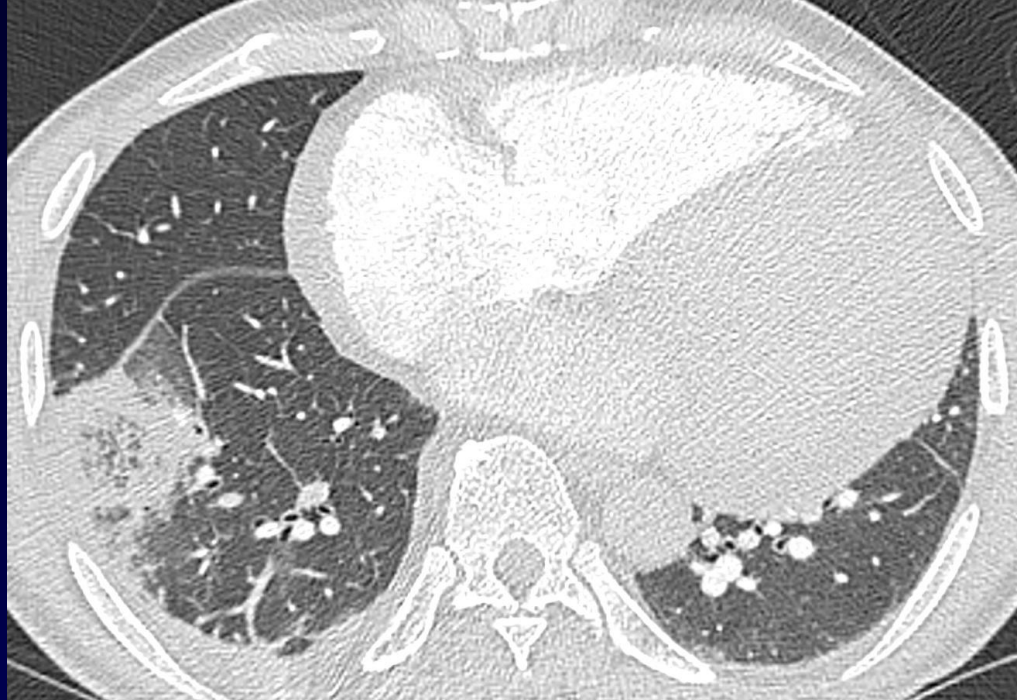

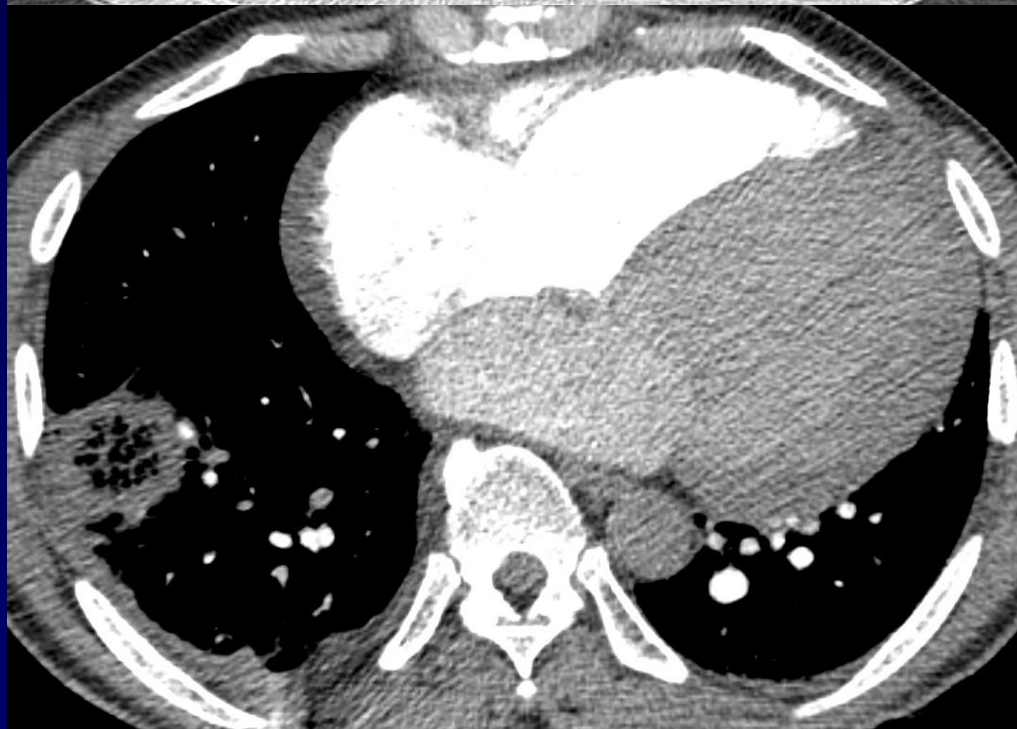

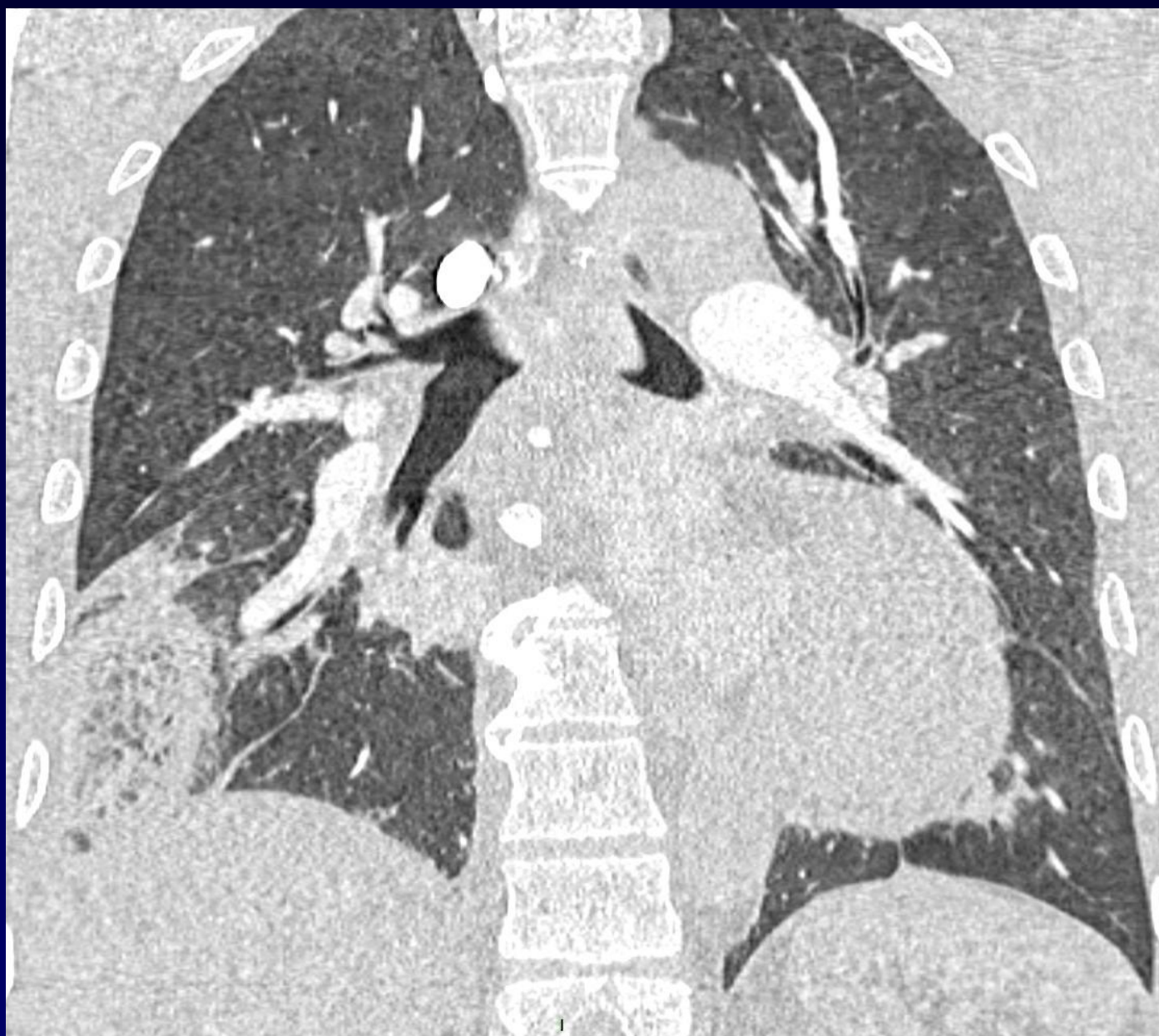

Diagnostic ?

Diagnostic

Infarctus pulmonaire









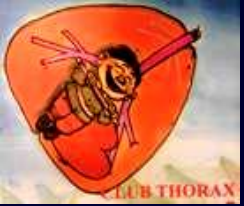

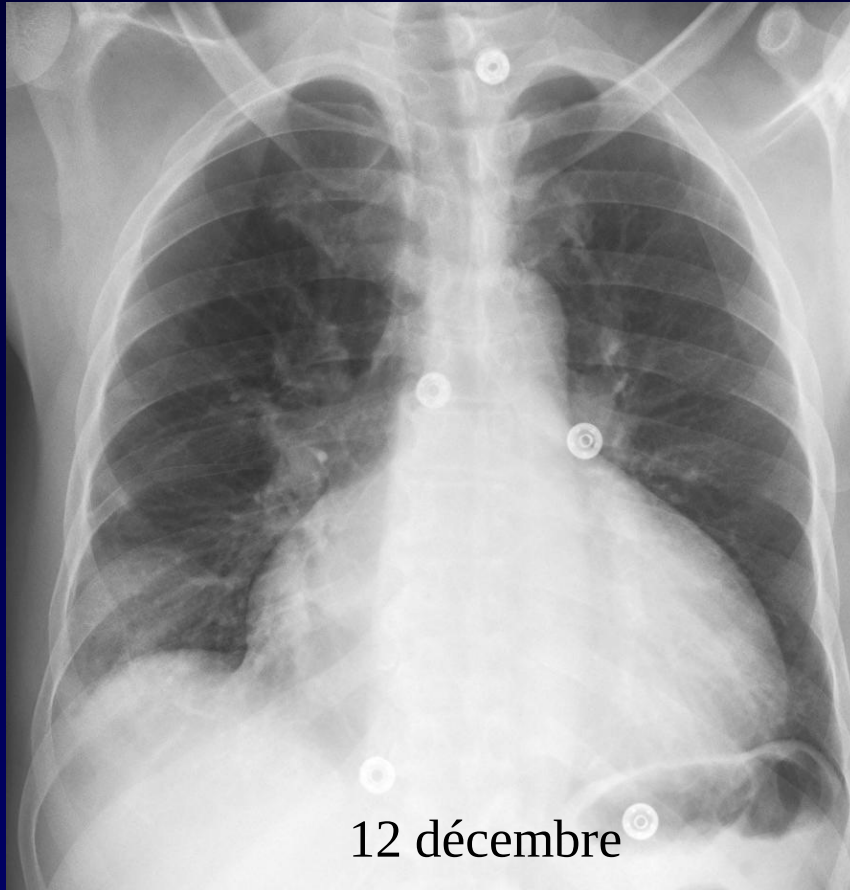

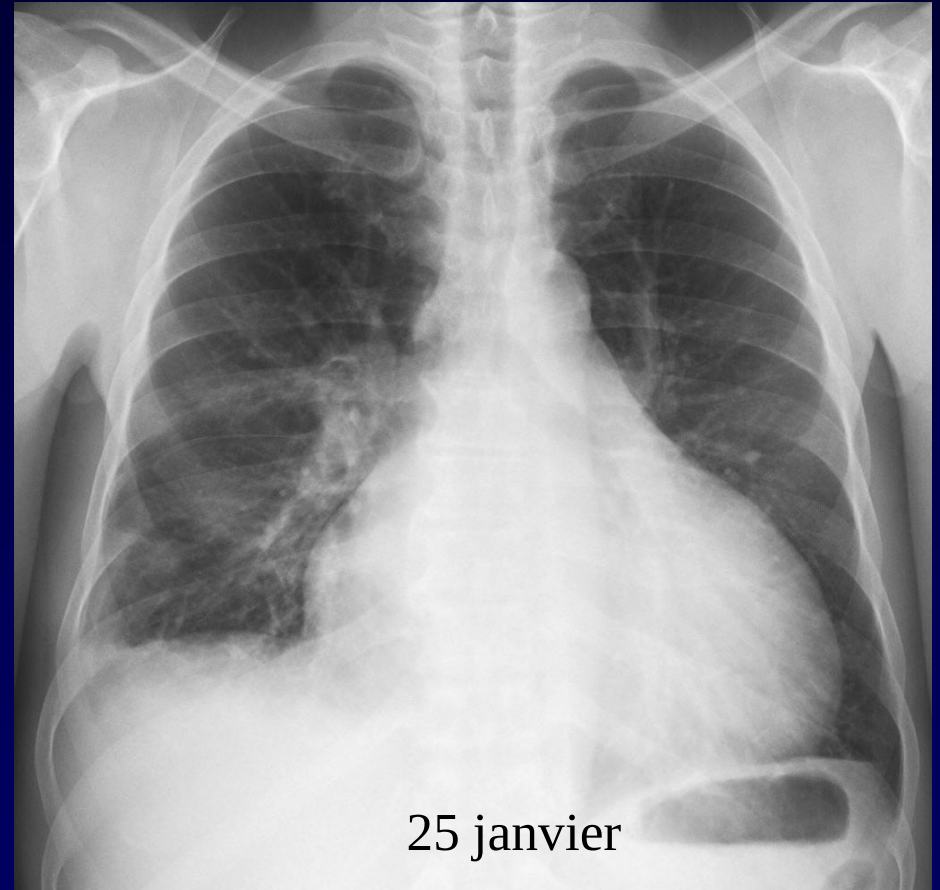

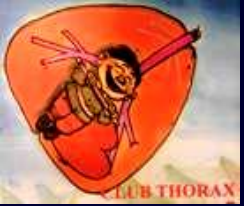

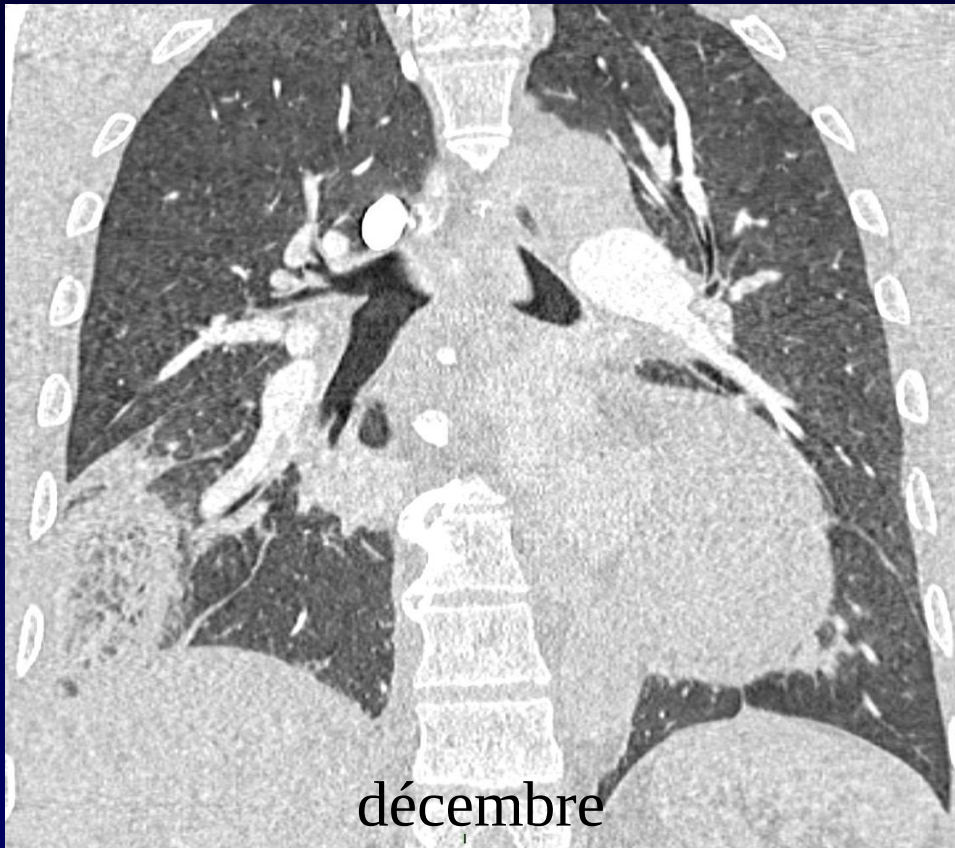

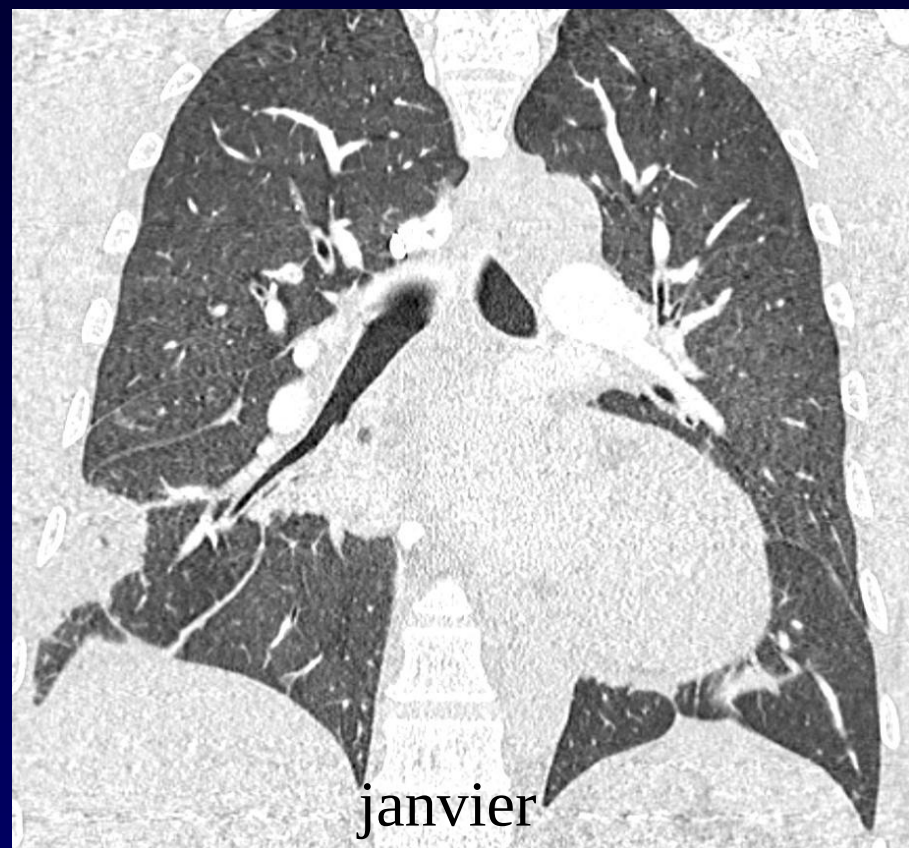

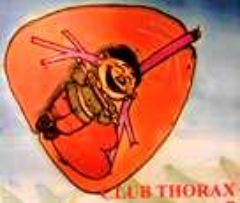

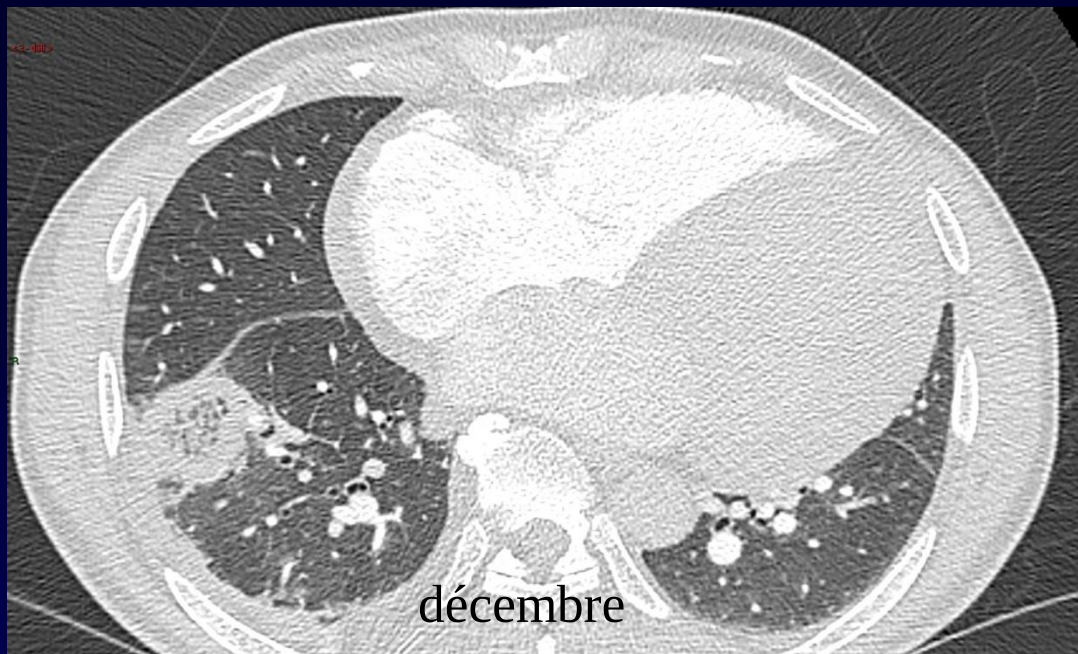

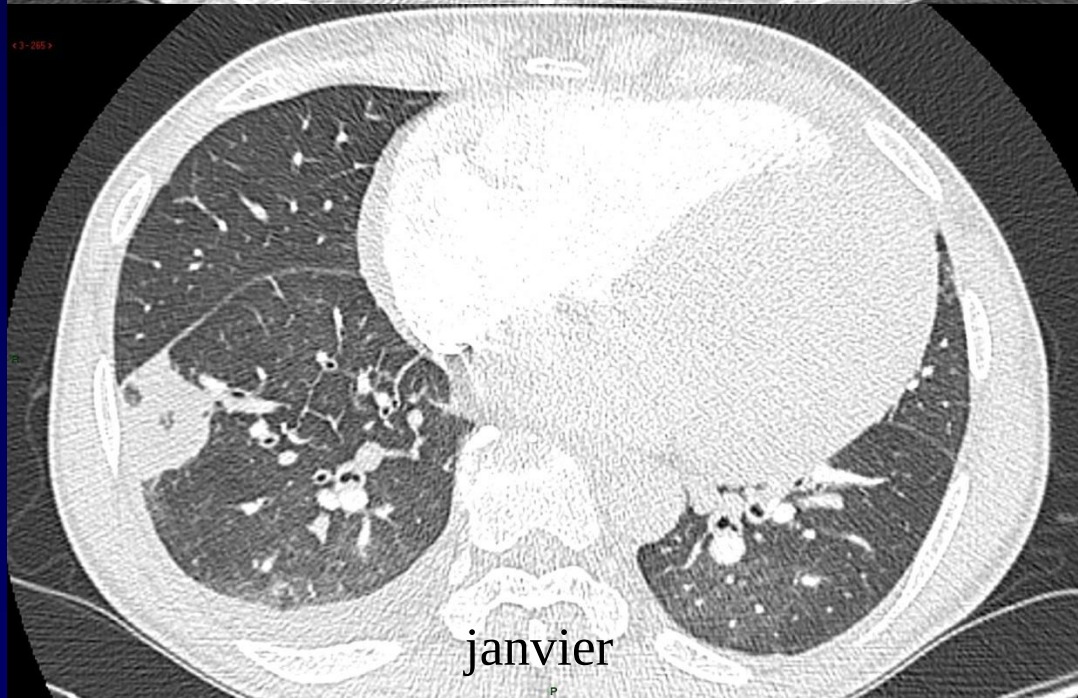

Décompensation cardiaque ayant fait découvrir une cardiopathie dilatée

Découverte fortuite d'un très probable infarctus pulmonaire

Décision de traitement anticoagulant malgré l'absence de défaut endoluminal mis en évidence au sein des artères pulmonaires